con corazón

Secours Dentaire International
Dental-Aid International

CASE 03

GENERAL INFORMATION:

- **Sex:** Female
- **Age:** 47
- **Address:** Pacchanta, Ocongate – Cusco
- **Occupation:** Home

INTRAORAL EXAM - FRONTAL

Regular position

Smiling

EXTRAORAL EXAM - PROFILE

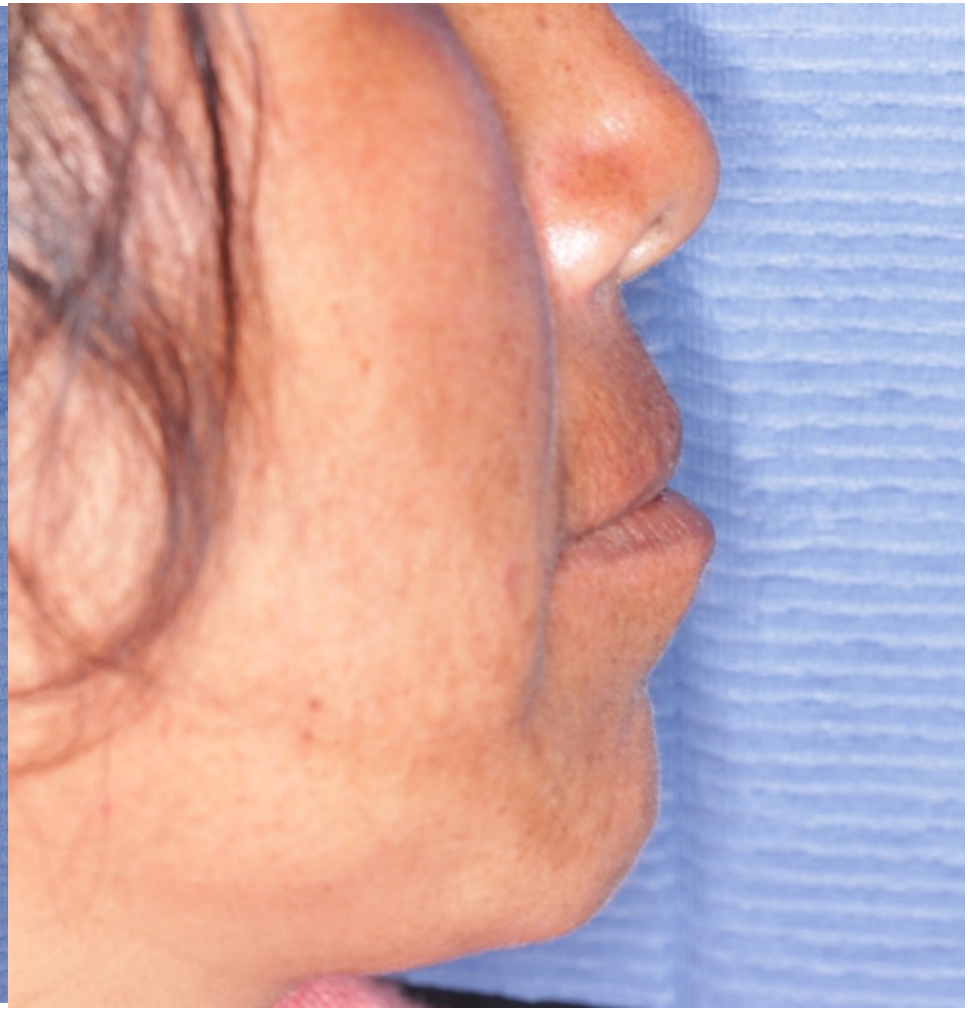

INTRAORAL EXAM

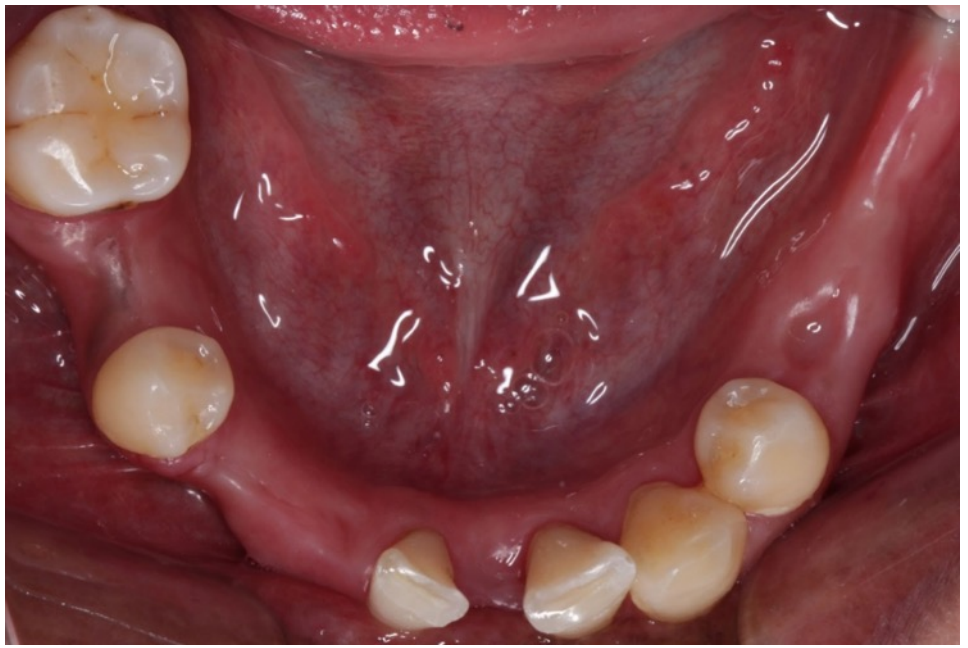

INTRAORAL EXAM

XRAYS

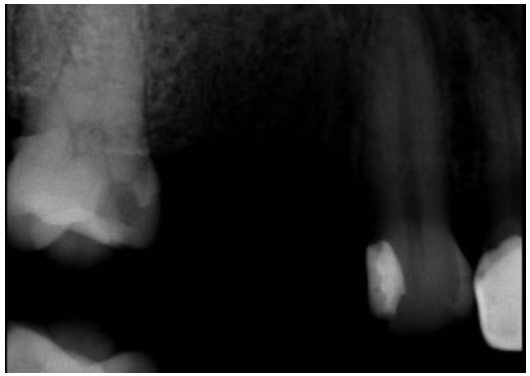

Tooth 1.7 y 1.3

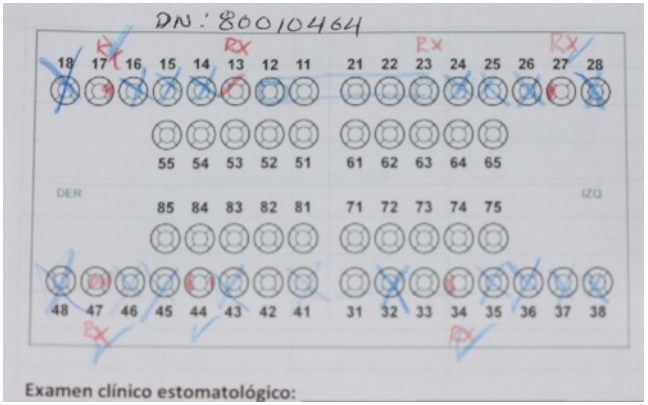

Tooth 2.6

Tooth 4.7 y 4.4

Tooth 3.4

DIAGNOSIS

- **Gingivitis associated to bacteria film**
- **Multiple dentin caries**
- **Partial bimaxilar edentulous**

TREATMENT PLAN

- **Dental cleaning**
- **Multiple fillings**
- **Bimaxilar partial dentures**

CLINICAL PROTOCOL

CLINICAL PROTOCOL

1st session

- Clinical exam
- Primary impressions
- Cast models parallelization
- Customized trays ellaboration

2nd session

- Biostatic preparation
- Definitive impressions

3rd session

- Metal structure try in
- Intermaxillary registration
- Articulation
- Artificial teeth selection

CLINICAL PROTOCOL

4th session
- Prueba del enfilado

5th session
- Instalación

6th session
- Control

➢INTERMAXILLARY REGISTRATION

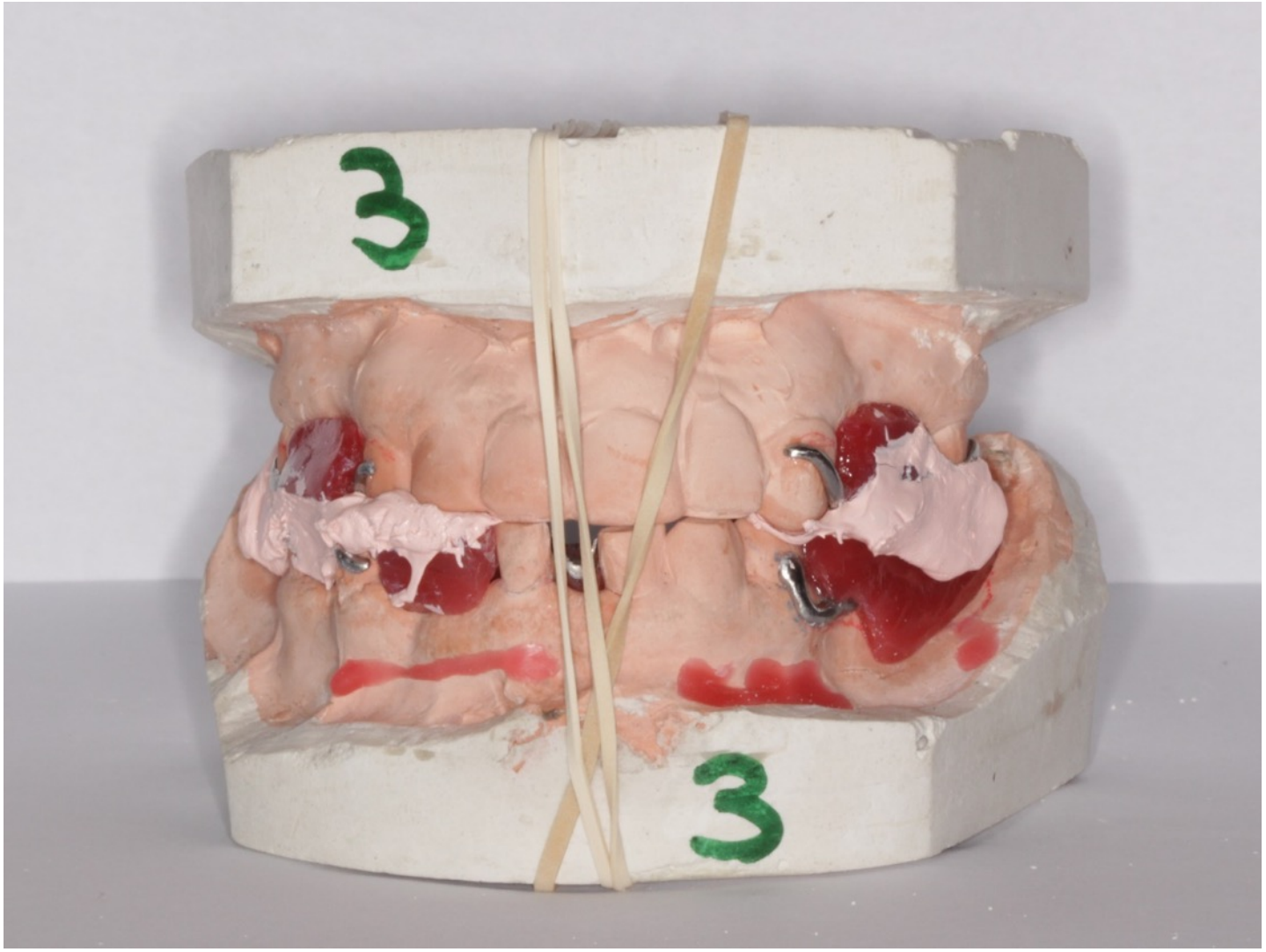

➢WAXED TEETH PHASE

➢TEETH TRY IN

Regular position

Smiling

➢TEETH TRY IN

Regular position

Smiling

➢INSTALLATION

➢INSTALLATION

➢Before

➢After

➢Before

➢After

con corazón

Secours Dentaire International

Dental-Aid International