con corazón

Secours Dentaire International
Dental-Aid International

CASE Nº 04

GENERAL INFORMATION:

- **Sex:** Female
- **Age:** 61
- **Address:** Pacchanta, Ocongate – Cusco
- **Occupation:** Home

EXTRAORAL EXAM - FRONTAL

Regular position

Smiling

EXTRAORAL EXAM - PROFILE

INTRA-ORAL EXAM

ODONTOGRAM & X-RAYS

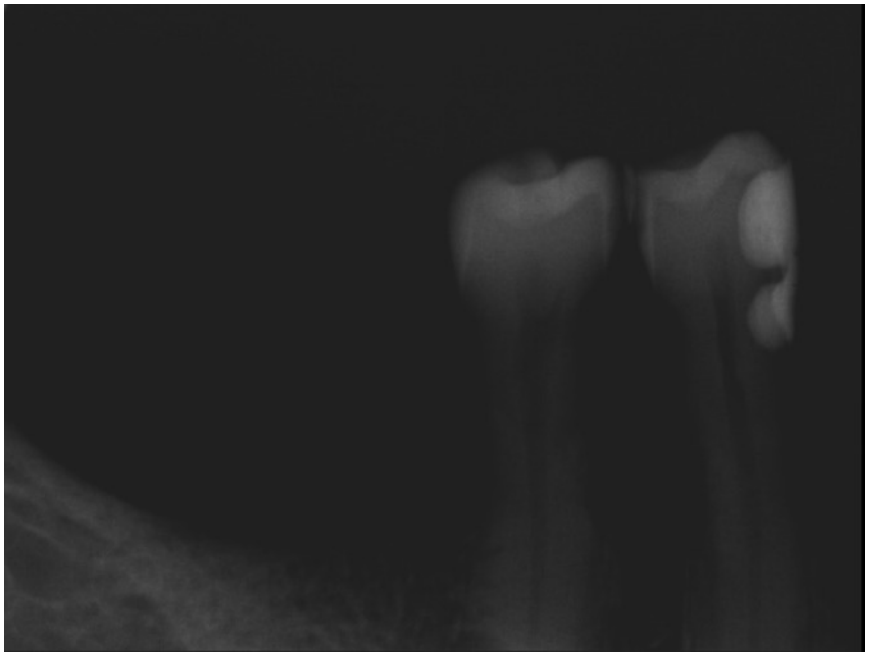

Tooth 4.4 y 4.5

DIAGNOSIS

- **Gingivitis associated to plaque**
- **Dentin caries**
- **Total upper edentulous**
- **Partial inferior edentulous**

TREATMENT PLAN

- **Dental cleaning**
- **Fillings**
- **Complete upper denture**
- **Partial lower denture**

CLINICAL PROTOCOL

CLINICAL PROTOCOL

1st session

- Clinical exam
- Primary impression
- Parallelization of cast models
- Customized trays ellaboration

2nd session

- Bioestatic preparation
- Definitive impressions

3er session

- Metal structure try in
- Intermaxillary registration
- Articulation in articulator
- Artificial teeth selection

CLINICAL PROTOCOL

4th session
- Teeth try in

5th session
- Installation

6th session
- Follow up

➢DEFINITIVE IMPRESSION

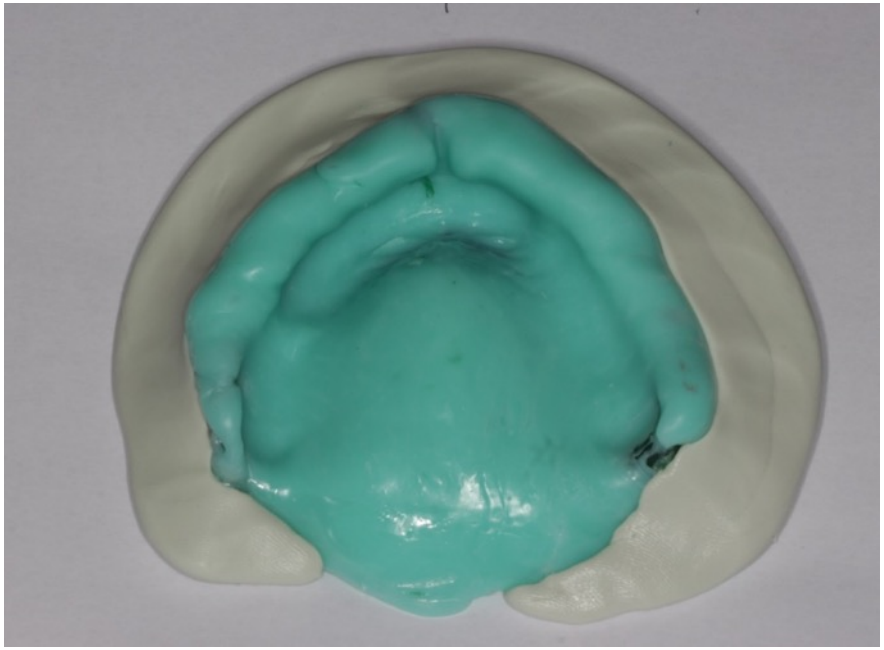

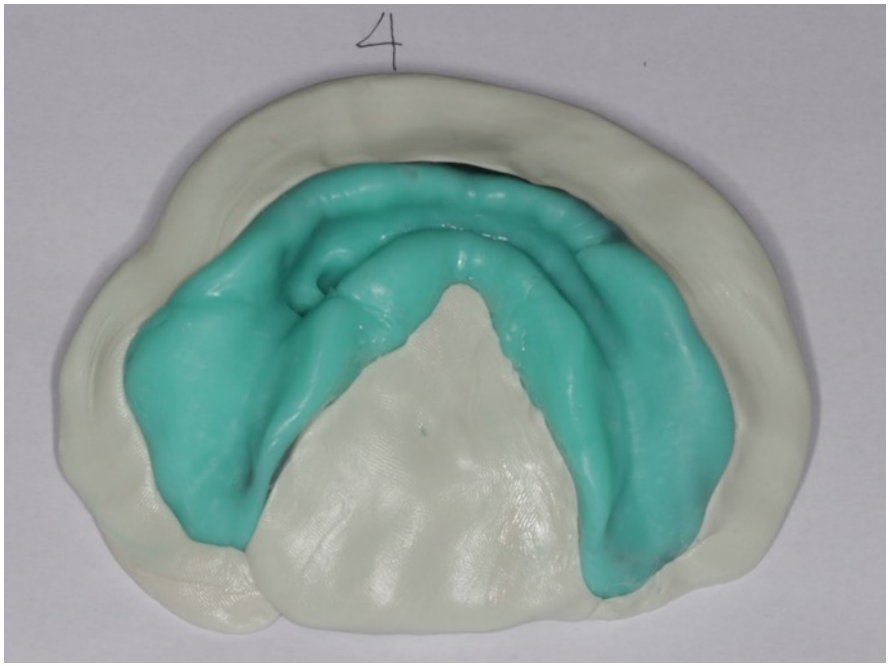

➢INTERMAXILLARY REGISTRATION

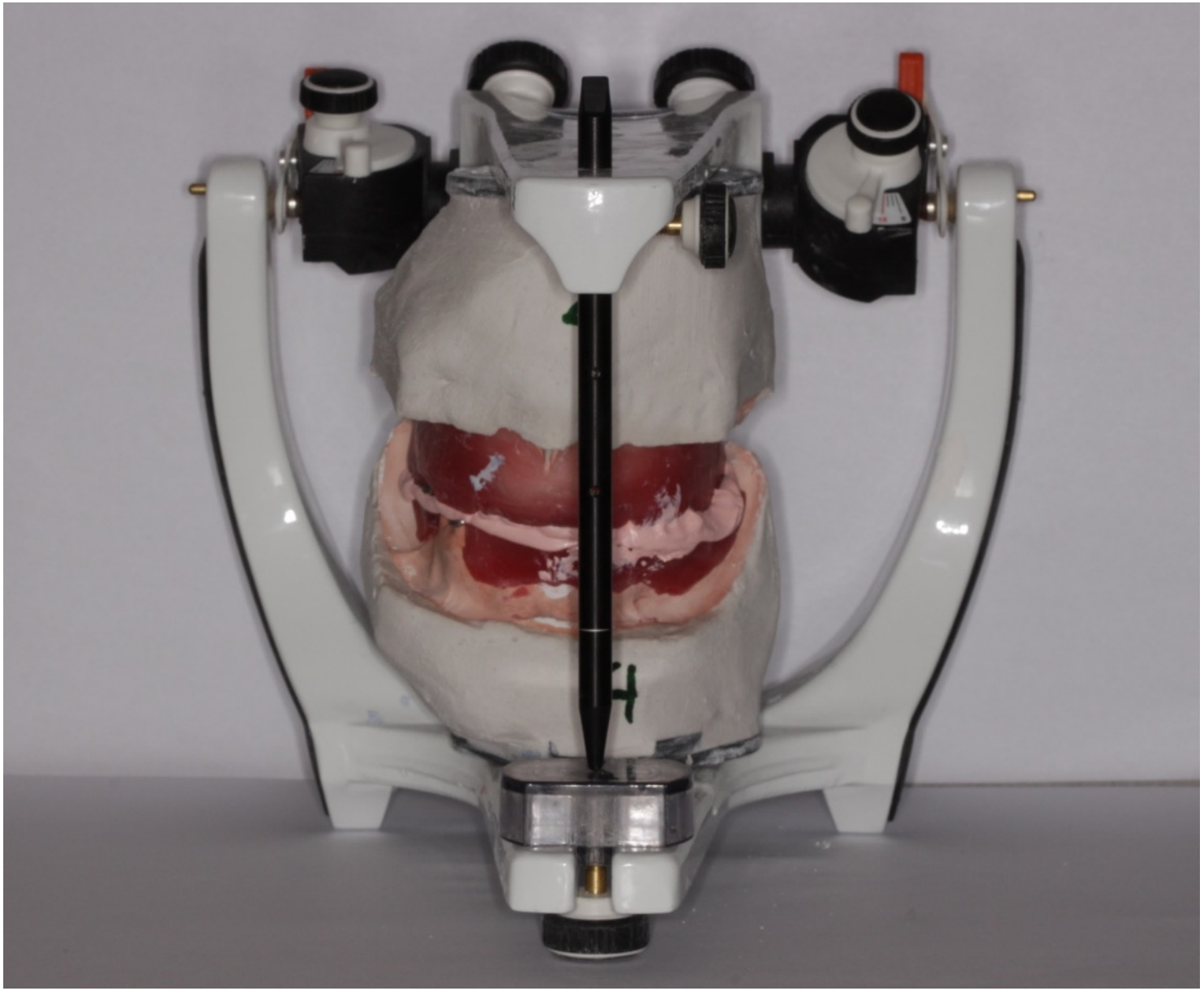

➢TEETH TRY IN

➢TEETH TRY IN

Regular position

Smiling

➢INSTALLATION

➢BEFORE

➢AFTER

➢BEFORE

➢AFTER

con corazón

Secours Dentaire International

Dental-Aid International